- 
- 41 year-old female
  - History:
    - Admission due to abdominal pain and respiratory distress
    - Incidental finding in adrenal gland
  - Past history:
    - Anemia



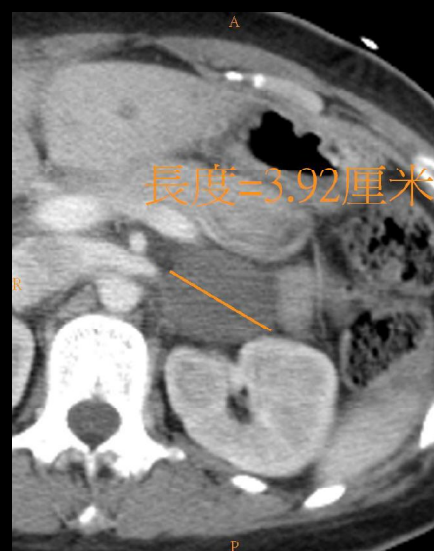

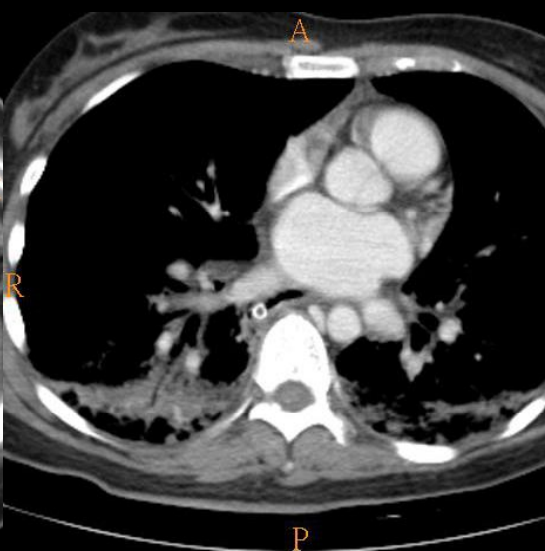

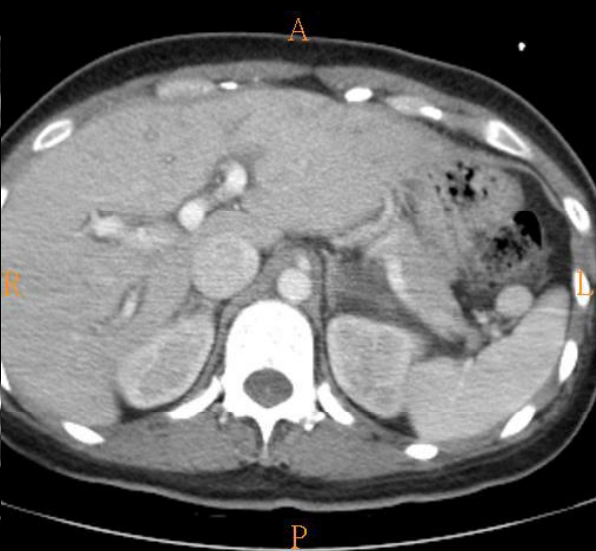

10 days later



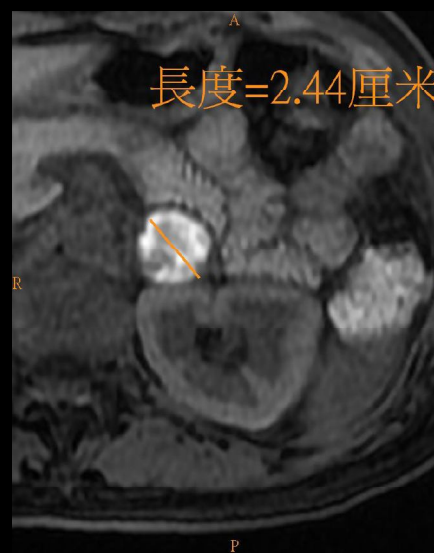

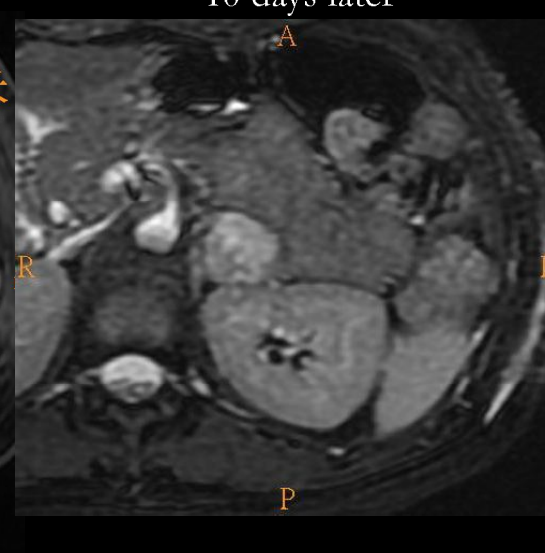

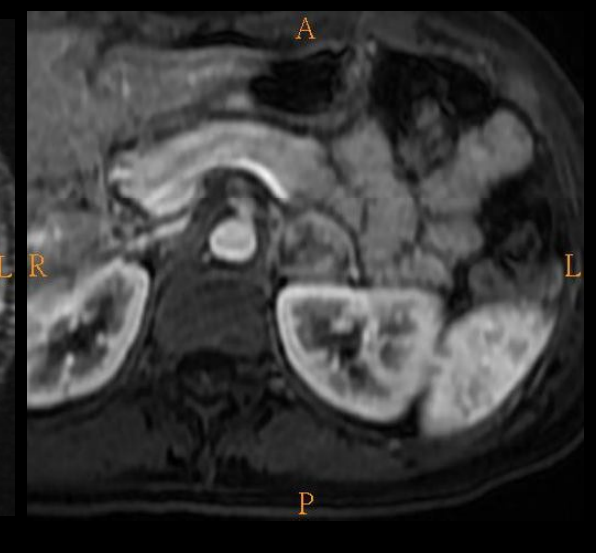

- Surgery, sepsis, burn or hypotension
- Pregnancy, administration of adrenocorticotrophic hormone, or steroid

### Clinical presentation

- Abdominal pain, vomit, fever, weakness, hypotension and altered conscious state
- Difficult diagnosis due to severe illness

increases endogenous secretion of  
adrenocorticotrophic hormone

- Increase in adrenal vascularity
- Elevation of adrenal venous pressure from  
venoconstriction during shock
- $\pm$  meningococcal or other septicemia
- Adrenal vein thrombosis (catecholamine, thrombin,  
fibrin, and endotoxin)
- Adrenal intraglandular