

與大師對談
黃國書主任

2019-09

- 依照臨床時序，請大師模擬一線放射科醫師；於未知診斷，或者有限度臨床線索之情形下，進行閱片及解讀。
- 鑑別診斷為主要，確定診斷為次要。
- 目的在於學習大師之影像判讀邏輯思考。
- 請大師給予本院影像品質建議。
- Protocols, techniques, etc.

CASE 1

20 Y/O MAN

Brief history

- 20 y/o man
- PHx: no major disease.
- Chief complain :
 - Right ankle pain for months

Imaging studies

- xray
- MRI of right ankle (No C)

R



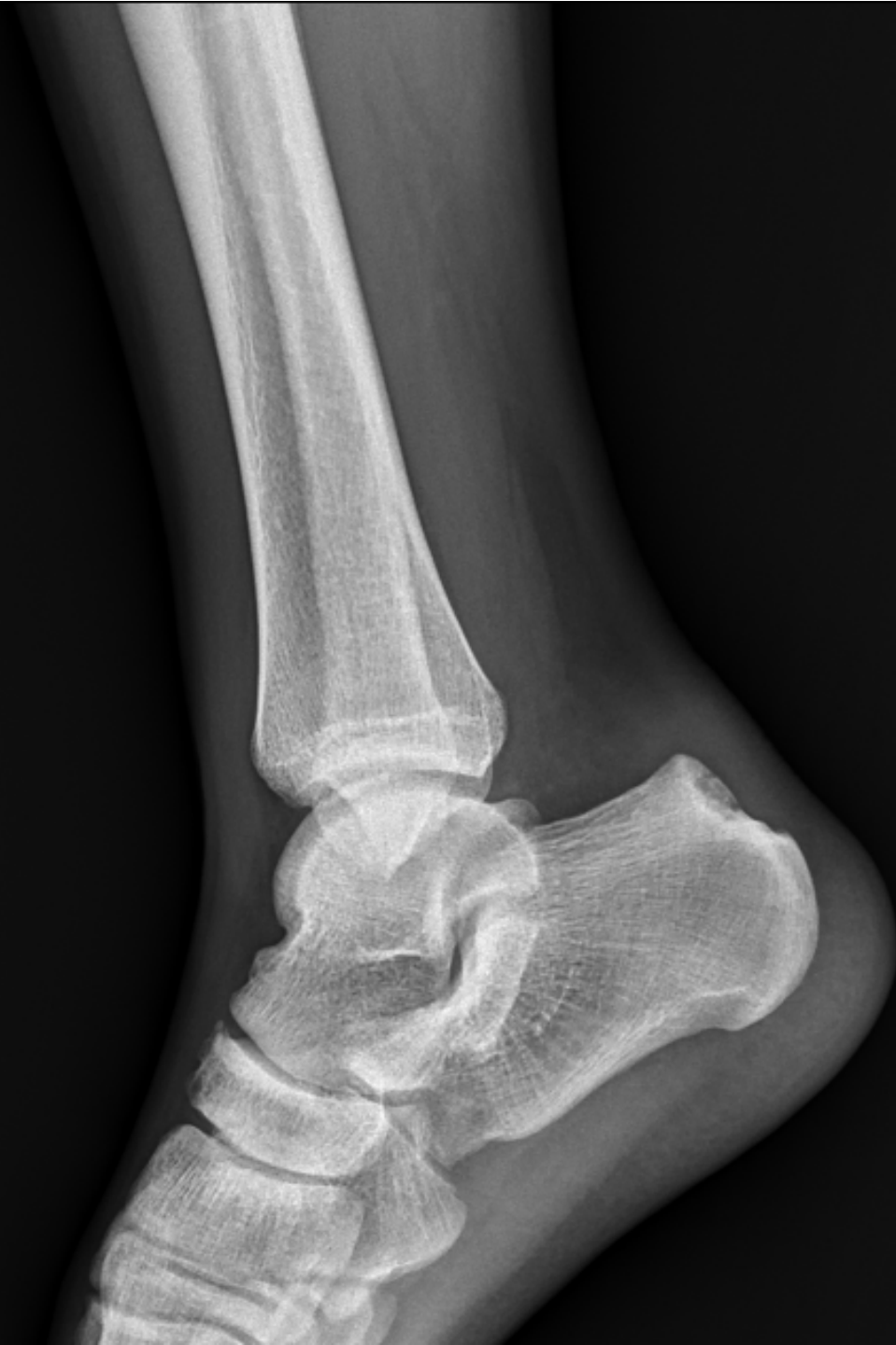

T1



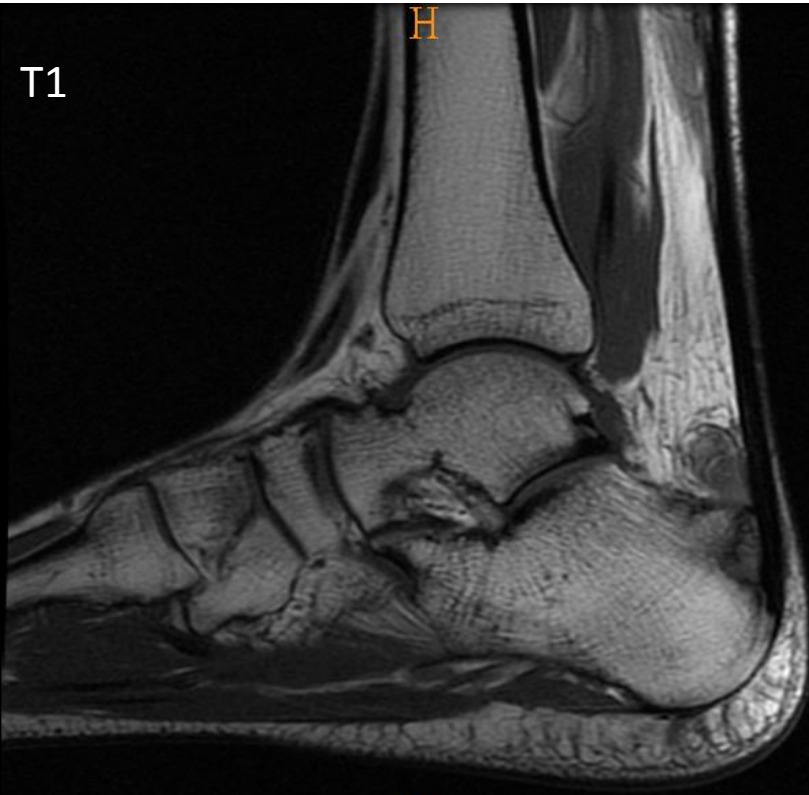

H

P A

STIR



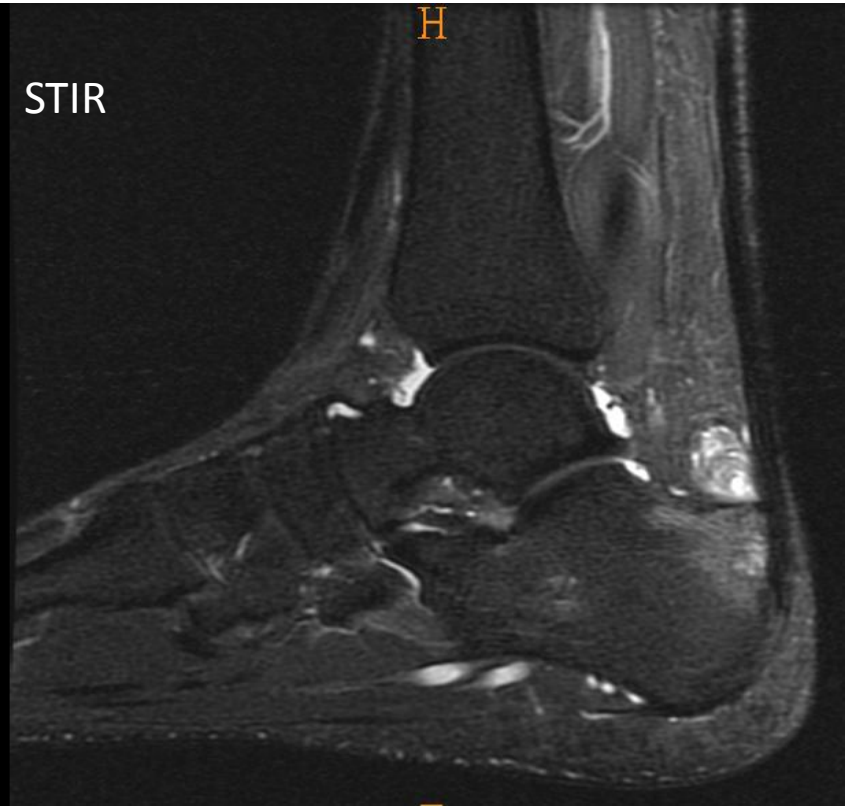

H

DDx:

- Haglund deformity with retrocalcaneal bursitis
- Achilles tendinopathy

Haglund deformity (pump bump heel)

- S/S: pain at the back of the heel.
- associated with calcaneal spurs, and the wearing of high heels
- MRI: used in questionable cases.
- Haglund syndrome refers to the triad of
 - Insertional achilles tendinopathy
 - Retrocalcaneal bursitis
 - Superficial retro-tendon Achilles bursitis