

# 與大師對談

李潤川主任

2019-10

- 依照臨床時序，請大師模擬一線放射科醫師；於未知診斷，或者有限度臨床線索之情形下，進行閱片及解讀。
- 鑑別診斷為主要，確定診斷為次要。
- 目的在於學習大師之影像判讀邏輯思考。
- 請大師給予本院影像品質建議。
- Protocols, techniques, etc.

**CASE 1**

**60 YEARS OLD WOMAN**

# Brief history

- 60 years old woman.
- PHx: Hypertension
- Chief complain:
  - Pancreatic tail lesion was accidentally found at other hospital, for further survey.

# Imaging studies

- Pancreas MRI +C
- Pancreas CT +C

No C



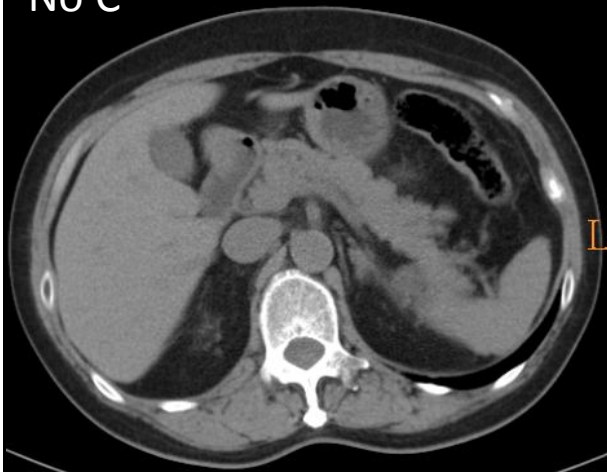

A-phase



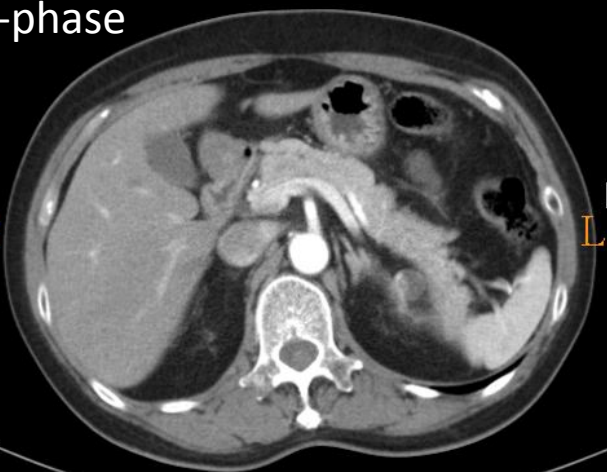

V-phase

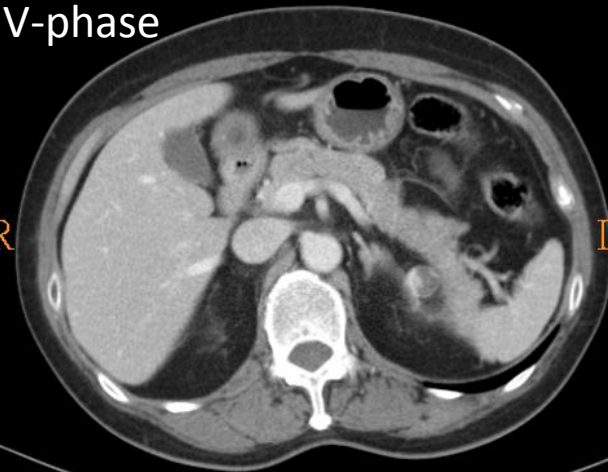

P  
A

P  
H

P

Delay phase



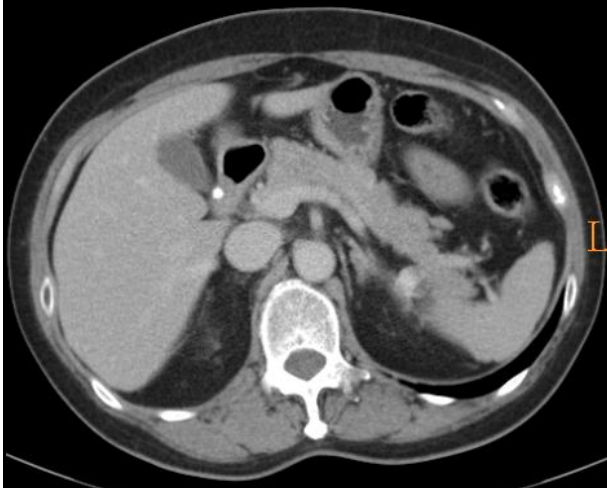

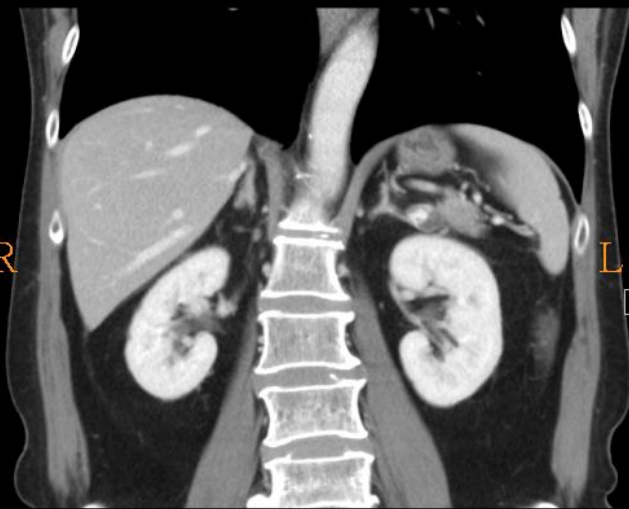

L R

L

T2



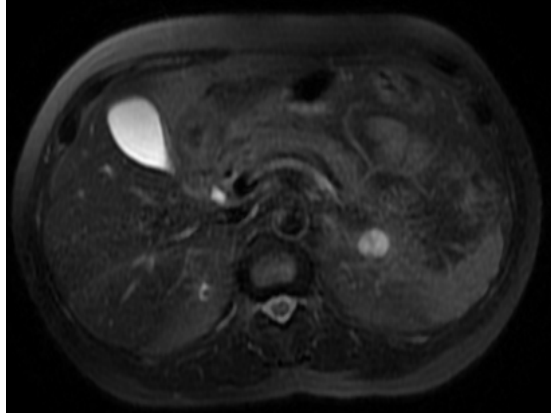

DWI



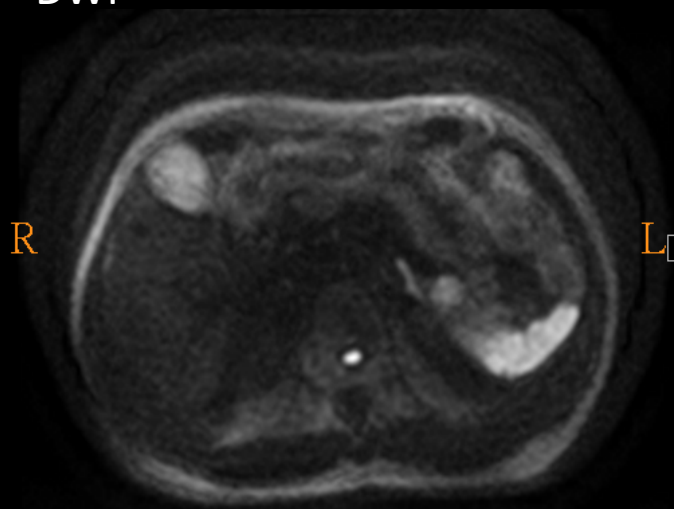

Delay phase



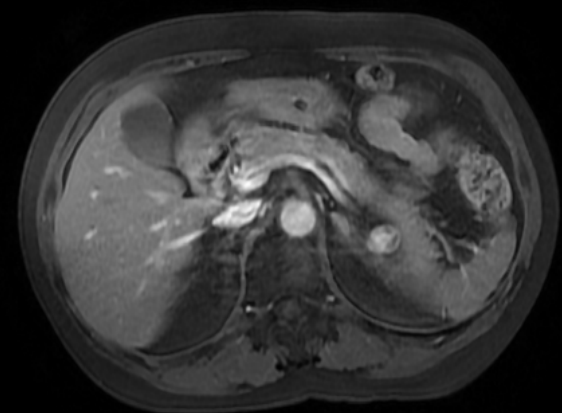

L R

L R

P  
A

P  
A

P  
A

LAVA



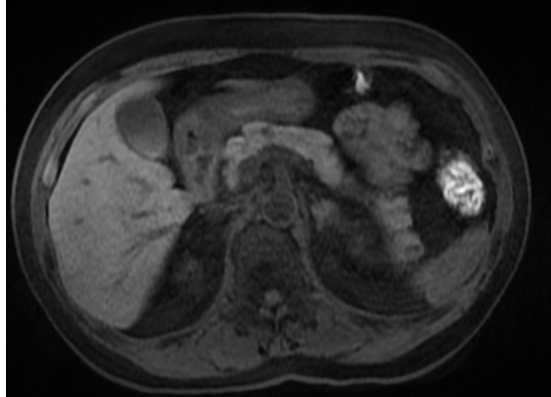

In phase



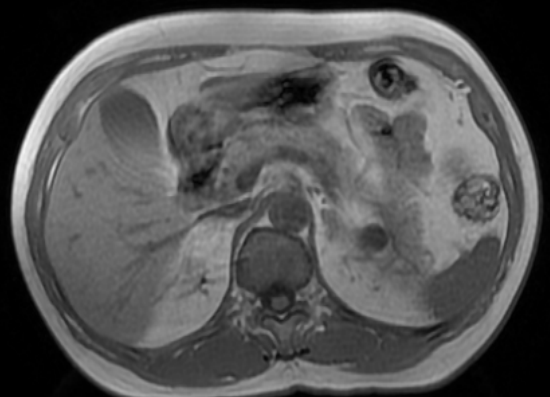

Out phase



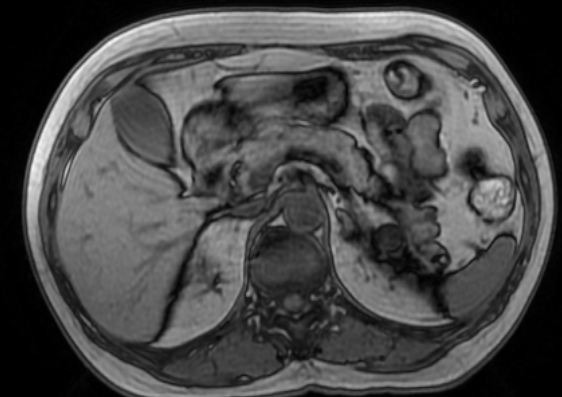

L R

L R

## DDx:

- At adrenal or pancreas ?
  - Pheocromocytoma
  - Pancreatic neuroendocrine tumor
  - Hypervascular metastasis



- Received operation.
  - Final diagnosis: **anastomosing hemangioma**
  - Located at fatty tissue.

- Anastomosing hemangioma
  - Benign vascular tumor
  - Pathology mimic well-differentiated angiosarcoma
  - Originally described in the genitourinary tract(Kidney) (2009)
  - Other location: anterior mediastinum, uterine cornu, infundibular pelvic ligament, and upper arm, paraspinal soft issue.